Journal of Pharmaceutical Sciences and Research

www.ipsr.pharmainfo.in

# Knowledge, Attitude and Practice of Various Impression Techniques available for Flabby Ridge in Edentulous Patients among Dental Interns

Fahmida binti Abd Rahman BDS, Ashish.R.Jain MDS, MD.ACU.VARMA

<sup>a</sup>Second Year, Department of Prosthodontics, Saveetha Dental College and Hospital, Chennai, India. <sup>b</sup>Reasearch Scholar, Reader, Department of Prosthodontics, Saveetha Dental College and Hospitals, Saveetha University, Chennai, India.

#### **Abstract:**

**Background:** Prosthesis choices on impression techniques for patients associated with flabby ridges may be varies from one another. The intern's feedback is evaluated to investigate influence for the choice of impression techniques for flabby ridges. This review article presents various techniques that can be used for making impression in flabby ridge areas especially for edentulous patients.

**Aim :**To assess knowledge, attitude and practice of various impression techniques available for flabby ridges in edentulous patients among interns.

**Material and methods:** A self administered questionnaire consists of 14 questions with 'yes' and 'no' pattern was prepared to obtain information about knowledge, attitude and practice towards various impression techniques for flabby ridges among edentulous patients. A total of 50 intern students major in BDS, ageing from ranged of 23-25 years were chosen as the participants. The responses from all students are collected within 15 days. The questionnaires were distributed manually to them. After collecting data, statistical analysis was done.

**Result:** In this current study, a total of 50 interns were included in this study (30% female, 20% male), ageing from ranged of 23 to 25 years. Concerning for the confidency in diagnosing case related to flabby ridges patients, 56% of interns were confident enough in diagnosing the case whereas 44% of interns still not confident about it.

**Conclusion:** To conclude, most of them prefer conventional prosthesis to counteract many problems by the flabby ridges in comparison to surgical procedure or fixed or removable implant retained prosthesis.

Keywords: flabby ridge, techniques, impression, complete denture, retention

#### **INTRODUCTION:**

A well fabricated complete denture should posses good quality of support and retention in order to perform its function properly<sup>1</sup>. The whole functional denture-bearing region should be recorded during impression process to offer maximum support, retention and stability of the denture<sup>2</sup>. Wearing ill denture for long period of time may lead to bone resorption especially in the anterior maxillary edentuous areas. With the advancing time, it may results in excessively bone resorption and flabby ridges <sup>3,4</sup>. Based on glossary of prosthodontics terms, flabby ridge can be refer as excessive movable tissue<sup>5</sup>. Flabby ridge may lead to poor stability and support for the complete denture<sup>6</sup>. Proper recording of hypermobile tissues and stable occlusal contacts can help to manage flabby tisuses to certain extents 7. Commonly, the flabby ridges will be 2-4 mm in diameter<sup>8</sup>. The flabby ridge are frequently associated with the frontal part of the ridges and floating tubers maxilla9.Pathologically, these flabby ridges consist of mucosal hyperplasia, loosely and more dense collagenised connective tissue 10. Complete denture wearers associated with flabby ridges may need to undergo a number of difficulties such as pain and an ill-fitting denture<sup>11</sup>. Fabrication of a retentive maxillary denture for patients with fibrous maxillary ridge can be very challenging from a clinical perspective. Ways to overcome this problem are either by surgical removal of the fibrous ridges or modification of impression techniques. Eventhough removal of flabby ridges by surgically will leave a firm ridge but it will decrease the stability of the denture. These problems can be managed by using specific impression technique based on patient's condition<sup>12</sup>.

## MATERIAL AND METHODS:

The study was conducted as a descriptive survey of private dental practitioners in the Chennai city, Tamil Nadu, India. A self administered questionnaire consists of 14 questions with 'yes' and 'no' pattern was prepared to obtain information about knowledge, attitude and practice towards various impression techniques for flabby ridges among edentulous patients. (Table 1) A total of 50 intern students major in BDS, ageing from ranged of 23-25 years were chosen as the participants. The responses from all students are collected within 15 days. The questionnaires were distributed manually to them. After collecting data, statistical analysis was done.

## **RESULTS:**

The specific sample study on dental students is a good reflection in terms of knowledge ,attitude and practice on various impression techniques for patients with flabby ridges. In this current study, a total of 50 interns were included in this study ( 30% female, 20% male),ageing from ranged of 23 to 25 years . Concerning for the confidency in diagnosing case related to flabby ridges patients , 56% of interns were confident enough in diagnosing the case whereas 44% of interns still not

confident about it . This is maybe because they were not exposed to many cases like this yet. Knowledge on management options for flabby ridges recorded 62% of interns knew about it while 48% of them still unaware of it. Also, more than half of the interns unaware that removable implant prosthesis can provide more stability and retention in comparison to conventional prosthesis . This shows they had lack of knowledge on this particular question. Then, majority of the interns concern about causes of flabby ridges and aware that window impression technique is one of the techniques used during impression making for flaby ridges patients. On the other hand, about 68% of them agreed that impression plaster is the only material that can be used for window impression technique and 32% of

interns do not agree about it. Based on interns' opinion, 80% of interns think that flabby ridge compromises stability of a denture while the others think on the opposite way. Apart from that, 80% of interns denied that surgical excision is the best option of treatment for patients with flabby ridges. However, 20% of them agreed that it was the best choice in treating the case. Based on the awareness impression techniques various available approxiamately 70% of interns aware of it . Based on this study also, more than half of the interns stated that maxillary anterior region is the commonest site for flabby ridges. This study also revealed that flabby ridge is more common in males compare to female patients (Figure 1).

**TABLE 1**: The table shows the result of knowledge, attitude and practice of various impression techniques available for flabby ridge in edentulous patients among interns.

	Questions	n = 50 (%)
	-	11 – 30 (76)
	Are you confident in diagnosing flabby ridges patients?	23 (56)
1.	a)Yes	22 (44)
	b)No	22 ( )
	Are you aware of management options for flabby ridges?	31 (62)
2.	a)Yes	16 (38)
	b)No	10 (30)
3.	Do you acknowledge that fixed or removable implant retained prosthesis is one of the way to manage flabby	
	ridge?	41 (82)
	a)Yes	9 (18)
	b)No	
4.	Are you aware that fixed or removable implant retained prosthesis will provide more stability and retention in	
	comparison to conventional prosthesis?	23 (46)
	a)Yes	27(54)
	b)No	, ,
5.	Do you agree that surgical procedure is rarely used in comparison to conventional prosthesis?	45 (00)
	a)Yes	45 (90)
	b)No	5 (10)
6.	Are you aware that flabby ridge occured when natural teeth oppose an edentulous ridge?	
	a)Yes	48 (96)
	b)No	2 (4)
7.	Are you aware that window impression technique can be applied during impression making for flabby ridges?	
	a)Yes	41(92)
	b)No	4 (8)
8.	Do you agree that impression plaster is the only material that can be used for windows impression technique?	
	a)Yes	34 (68)
	b)No	16 (32)
	Do you think flabby ridge compromises stability of a denture?	
9.	a)Yes	40 (80)
<i>)</i> .	b)No	10 (20)
10.	Do you agree that flabby ridge is indirect sequelae of wearing complete denture?	
	a)Yes	33 (66)
	b)No	17(34)
	Is surgical excision of flabby ridge is the best line of treatment?	
11.	•	10(20)
	a)Yes	20(40)
	b)No	
12.	Are you aware of various impression techniques available for recoding of flabby ridge. If yes which one would	25/70)
	you opt first?	35(70)
	a)Yes	15(30)
	b)No	
	Do you agree maxillary anterior region is the most common site for flabby ridge?	42(84)
13.	a)Yes	8(16)
	b)No	5(10)
14.	Flabby ridge is more common in males?	31(62)
	a)Yes	19(38)
	b)No	17(30)

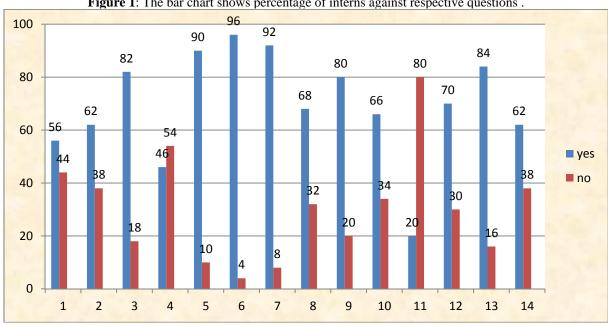

**Figure 1**: The bar chart shows percentage of interns against respective questions.

## **DISCUSSION:**

Restoration of functions ,esthethic and maintenance of patient's health are the basic objectives for an ideal complete denture theraphy <sup>13</sup>. Ideal complete denture are required for proper speech, mastication ,esthetics, structural balance and comfort of an individual <sup>14</sup>. Impression making is the most common procedure carried out in complete denture making. Whole functional bearing area should be recorded during impression making .However, presence of flabby ridges in some patients' mouth would rise problems for the prosthesis especially for the one that are still in in producing a great impression. Different patients will have different level of flabby ridge and the site also will not be in the same manner .Based on this study,it can be stated that maxillary anterior region is the commonest site for flabby ridge. In order to record an impression of this area without displacing the flabby tissue special impression techniques are required. This study was done to assess the knowledges, attitudes and practices of various impression techniques for flabby ridge patients among interns. From the study, it can be seen that most subject were aware of management options available for treating patients with flabby ridges. In my opinion, this is maybe because of increase in technology, media and healthcare awareness conducted by government . Attitude towards application of various impression techniques change in different interns. When being asked about whether surgical procedure is the best line of treatment for flabby ridges, majority denied about that. Yet, there are still some of them agreed that it is the best line of treatment . In terms of practice, most of them prefer conventional prosthesis to counteract many problems by the flabby ridges in comparison to surgical procedure or fixed or removable implant retained prosthesis. In my opinion, although fixed or removable implant prostheses will give more retention, stability and oral function than conventional prosthodontics but it depends on themselves

15 . The clinical choice of impression based on personal preference is accepted since it is slightly impossible to master all impression techniques available.

## **CONCLUSION:**

Obtaining a highly stable and retentive denture base on a flabby ridge has always been an issue for most of the prosthodontists. Management of flabby ridges especially in edentulous patients by surgical procedure only applicable for some patients. From the view of conventional prosthodontics, there are numerous methods of impression making available which can overcome the problems arise by fibrous tissue during denture fabrication. To conclude, most of them prefer conventional prosthesis to counteract many problems by the flabby ridges in comparison to surgical procedure or fixed or removable implant retained prosthesis. Also, most of them still lack of confident in diagnosing patients with flabby ridges.

### **REFERENCES:**

- 1. Fenlon M R, Sherriff M, Walter J D. Comparison of patients' appreciation of 500 complete dentures and clinical assessment of quality. Eur J Prosthodont Rest Dent 1999; 7: 11-14
- The British Society for the Study of Prosthetic Dentistry. Guidelines in prosthetic and implant dentistry. London: Quintessence, 1996
- Crawford RWI, Walmsley AD. A review of prosthodontics management of fibrous ridges. Br Dent J. 2005;19;9:715-19
- Lynch CD, Allen PF. Management of the flabby ridge: Using contemporary materials to solve an old problem. Br. Dent. J. 2006:200: 258-61
- The glossary of prosthodontics terms. J Prosthetet Dent 2005;94:10-5.
- MacEntee MI. Identifying the Problem. The Complete Denture. A Clinical Pathway. Chicago: Quintessence;1996. p. 1-7.
- Bindhoo YA. Thirumurthy VR, Kurien A. Complete mucostatic impression: A new attempt. J Prosthodont 2012;21:209-14.
- Kumar, et al.: Impression techniques for hypermobile alveolar mucosa.Int J Health Allied Sci 2012;1:255-67.
- Zarb GA, Bolender CL, Carlsson GE. Boucher's prosthodontic treatment for edentulous patients. 11 th ed. St Louis: Mosby; 1999.312-23.

- Magnusson BC, Engström H, Kahnberg K-E. Metaplastic formation of bone and chondroid in flabby ridges. Br J Oral Maxillofac Surg 1986; 24: 300–305.
- 11. Basker RM, Davenport JC. Prosthetic treatment of the edentulous patient. 4th ed. Oxford: Blackwell. 2002;286–289
- Sajani R, Ranukumari, Impression Techniques for Effective Management of Flabby Ridge-An overview, Journal of Scientific Dentistry, 2(2), 2012.
- Winkler S. Essentials of complete denture prosthodontics (2nded). Delhi:AITBS2009;13
- Shigli, K., Hebbal, M., & Angadi, G. S. (2007). Attitudes towards replacement of teeth among patients at the Institute of Dental Sciences, Belgaum, India. Journal of dental education, 71(11), 1467-1475.
- Ashih R. Jain, Clinical Demonstration of Various Techniques for Effective Management of Flabby Ridges-An Overview, Journal of Disease and Global Health 7(4): 188-196,2016.